Joseph Schatzker
Marvin Tile

The Rationale of Operative Fracture Care



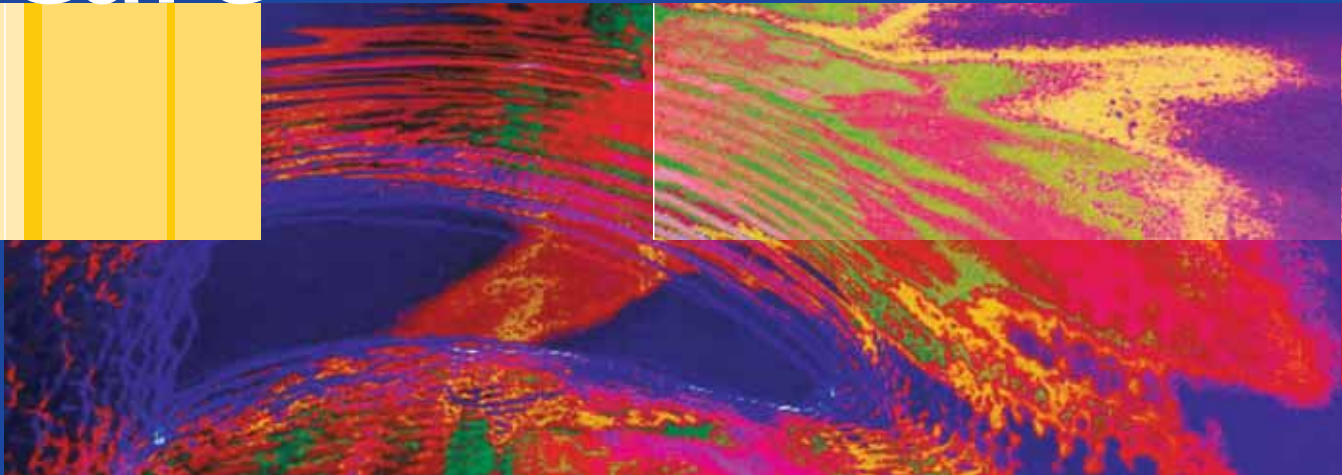

Third Edition

  Springer

Contents

Part I General Aspects of Internal Fixation

1 Principles of Internal Fixation

- J. SCHATZKER 3
- 1.1 Introduction 3
- 1.1.1 Mechanical Properties of Bone 3
- 1.1.2 Types of Load and Fracture Patterns 4
- 1.1.3 Classification of Fractures 4
- 1.1.4 Effects of Fracture 8
- 1.1.5 Soft Tissue Component and Classification of Soft Tissue Injuries 8
- 1.2 Aims of Treatment 9
- 1.3 Previous Experience with Internal Fixation 10
- 1.4 Rigidity and Stability 10
- 1.5 Methods of Absolutely Stable Fixation 11
- 1.5.1 Lag Screw 11
- 1.5.2 Lag Screw, Neutralization, and Buttressing 12
- 1.5.3 Tension Band Plate and Compression Plate 12
- 1.6 Methods of Relative Stability or Splinting 14
- 1.6.1 External Skeletal Fixation 14
- 1.6.2 Intramedullary Nailing 15
- 1.6.3 Bridge Plating 16
- 1.6.4 Methods of Reduction 17
- 1.7 Changes to the Early Concepts in Internal Fixation 18
- 1.7.1 Articular Fractures 21
- 1.7.2 Diaphyseal Fractures 22
- 1.7.2.1 Locked Intramedullary Nailing 22
- 1.7.2.2 Reaming 22
- 1.7.2.3 Bridge Plating 23
- 1.7.2.4 Blood Supply to Bone and Implants 23
- 1.7.2.5 The Limited Contact-Dynamic Compression Plate (LC-DCP) 23
- 1.7.2.6 The PC Fix or the Point Contact Plate (PCP) and Angularly Stable Fixation 24
- 1.7.2.7 The Advantages of Locked Fixation and Its Angular Stability 25
- 1.8 Biological Plating and Minimally Invasive Plate Osteosynthesis (MIPO) 27
- 1.9 Implant Failure and Bone Grafting 29
- 1.10 Implant Removal 30
- References 30

2 Intra-articular Fractures

- J. SCHATZKER 33
- 2.1 Introduction 33
- 2.2 Clinical Aspects 35
- 2.2.1 Physical Examination 35
- 2.2.2 Radiological Evaluation 35
- 2.3 Surgery 36
- 2.3.1 Timing 36
- 2.3.2 Approach and Technique 38
- 2.4 Postoperative Care 39
- 2.5 Late Intra-articular Reconstructions 39
- References 43

3 Open Fractures

- J. SCHATZKER and M. TILE 45
- 3.1 Introduction 45
- 3.2 Assessment of the Soft Tissue Wound 45
- 3.3 Classification 45
- 3.4 Management 46
- 3.4.1 Decision-Making 46
- 3.4.2 Immediate Treatment 46
- 3.4.3 Operative Treatment 47
- 3.4.3.1 Limb Salvage 47
- 3.4.3.2 Cleansing 47
- 3.4.3.3 Débridement 47
- 3.4.3.4 Choice of Fixation 48
- 3.4.3.5 Implant Selection 48
- 3.4.3.6 Care of the Soft Tissue Wound 50
- 3.4.3.7 Secondary Fracture Care 51
- 3.4.3.8 Open Joint Injuries 52
- 3.5 Summary 53
- References 54

Part II Fractures of the Upper Extremity

4 Fractures of the Proximal Humerus

- M. TILE 57
- 4.1 Introduction 57
- 4.1.1 General Considerations 57
- 4.1.2 Anatomy 57
- 4.1.3 Vascular Anatomy 58
- 4.1.4 Four-Segment Classification 58

4.1.5	Stability	58	6.2.1	Fractures of the Epicondyles	103
4.1.6	Surgical Difficulties	59	6.2.1.1	Fractures of the Lateral Epicondyle (13-A1.1)	103
4.2	Classification	59	6.2.1.2	Fractures of the Medial Epicondyle (13-A1.2)	103
4.3	Natural History and Surgical Indications	60	6.2.1.3	Fractures of the Lateral Condyle (B1)	105
4.3.1	Stable Fractures	60	6.2.1.4	Fractures of the Capitellum (13-B3.1)	105
4.3.2	Unstable Fractures	60	6.3	Fractures with a Poor Prognosis: The Extra-Articular Group A2 and A3 and Complete Articular Type C	106
4.3.2.1	Minimal Displacement	60	6.3.1	Supracondylar Fractures	106
4.3.2.2	Major Displacement	62	6.3.1.1	Natural History	106
4.3.3	Articular Fractures	68	6.3.1.2	Factors Influencing Decisions in Treatment	108
4.3.3.1	Impacted (Hill-Sachs)	68	6.3.1.3	Indications for Surgery	110
4.3.3.2	Humeral Head	69	6.3.1.4	Surgical Treatment	110
4.3.3.3	Glenoid Labrum	69		References	120
4.4	Management	74	7	Fractures of the Olecranon (12-B1)	
4.4.1	Assessment	74		J. SCHATZKER	123
4.4.1.1	Clinical	74	7.1	Introduction	123
4.4.1.2	Radiological	75	7.2	Methods of Evaluation and Guides to Treatment	124
4.4.1.3	Examination Under Anesthesia	75	7.3	Classification	124
4.4.2	Decision-Making	75	7.3.1	Intra-articular Fractures	124
4.4.2.1	Stable Fractures	75	7.3.1.1	Transverse (21-B1.1)	124
4.4.2.2	Unstable Fractures	75	7.3.1.2	Oblique (21-B1.1)	125
4.4.3	Surgical Technique	80	7.3.1.3	Comminuted Fractures and Associated Injuries	125
4.4.3.1	Timing	80	7.3.2	Extra-articular Fractures	126
4.4.3.2	Approaches	81	7.4	Surgical Treatment	126
4.4.3.3	Reduction	82	7.4.1	Positioning the Patient	126
4.4.3.4	Methods of Internal Fixation	83	7.4.2	Draping	126
4.4.3.5	Wound Closure	86	7.4.3	Tourniquet	126
4.4.3.6	Postoperative Care	87	7.4.4	Surgical Exposure	127
	References	88	7.4.5	Techniques of Reduction and Internal Fixation	127
5	Fractures of the Humerus (12-A, B, and C)		7.4.5.1	Transverse Fractures	127
	J. SCHATZKER	91	7.4.5.2	Transverse Fractures with Joint Depression	128
5.1	Introduction	91	7.4.5.3	Oblique Fractures	128
5.2	Indications for Surgery	91	7.4.5.4	Comminuted Fractures	129
5.2.1	Failure to Obtain a Satisfactory Reduction	91	7.5	Postoperative Care	129
5.2.2	Failure to Maintain Reduction	93		References	129
5.2.3	Injuries to the Chest Wall	93	8	Fractures of the Radial Head (21-A2.2, 21-B2.1, 21-B2.2, and 21-B2.3)	
5.2.4	Bilateral Humeral Fractures	93		J. SCHATZKER	131
5.2.5	Multiple Injuries	94	8.1	Introduction	131
5.2.6	Vascular Lesions	94	8.2	Mechanism of Injury	131
5.2.7	Neurological Lesions	94	8.3	Guides to Treatment	131
5.2.8	Fractures of the Shaft Associated with Intra-articular Fractures or Articular Extensions of the Fracture	95	8.4	Surgical Treatment	132
5.2.9	Open Fractures of the Humerus	95	8.4.1	Classification	132
5.2.10	Pathological Fractures of the Humerus	95	8.4.2	Positioning and Draping the Patient	133
5.3	Surgical Approaches	96	8.4.3	Surgical Exposure	133
5.4	Surgical Methods of Stable Fixation	96	8.4.4	Techniques of Reduction and Internal Fixation	133
5.4.1	Biomechanical Considerations	96	8.4.4.1	Comminuted Fractures	133
5.5	Postoperative Regimen	102	8.4.4.2	Split-Wedge Fractures	134
5.6	Removal of Internal Fixation	102	8.4.4.3	Impaction Fractures	134
	References	102	8.4.5	Postoperative Care	135
6	Fractures of the Distal End of the Humerus (13-A, B, and C)			References	135
	J. SCHATZKER	103			
6.1	Introduction	103			
6.2	Fractures with a Good Prognosis	103			

9 Fractures of the Radius and Ulna

M. TILE 137

9.1 Introduction 137

9.2 Natural History 137

9.2.1 Closed Treatment 137

9.2.2 Open Treatment 137

9.2.3 AO/ASIF Techniques 137

9.3 Management 138

9.3.1 Principles 138

9.3.2 Indications for Surgery 138

9.3.2.1 Fractures of Both Bones 138

9.3.2.2 Fracture of One Bone 139

9.3.2.3 Open Fracture of the Forearm 140

9.3.3 Timing of Surgery 140

9.3.4 Surgical Technique 142

9.3.4.1 Preliminary Considerations 142

9.3.4.2 Surgical Approaches 142

9.3.4.3 Reduction Techniques 144

9.3.4.4 Technique of Fracture Fixation 147

9.4 Special Considerations 154

9.4.1 Fractures of Both Bones of the Forearm 154

9.4.2 Fractures of One Bone 155

9.4.2.1 Fractures of the Radius with Distal Radioulnar Subluxation (Galeazzi) 155

9.4.2.2 Fractures of the Ulna 156

9.4.3 Fractures of the Forearm in Adolescents 159

9.4.4 Open Fractures of the Forearm 162

9.5 Complications 164

9.5.1 Radioulnar Synostosis 164

9.5.2 Stress Fracture 164

9.5.3 Refracture and Plate Removal 165

References 166

10 Fractures of the Distal Radius

T. S. AXELROD 167

10.1 Distal Radius Fractures 167

10.1.1 Classification 168

10.1.2 Imaging 168

10.2 Overview of Treatment Options Based on Fracture Configuration 170

10.3 Closed Treatment 171

10.4 Operative Management of Distal Radius Fractures 171

10.4.1 Percutaneous Pinning 171

10.4.2 Pins and Plaster 171

10.4.3 External Skeletal Fixation 172

10.4.4 Limited Open Reduction 172

10.4.5 Open Reduction and Internal Fixation 173

10.5 Algorithm for Treatment 173

10.6 Surgical Technique 174

10.6.1 External Fixation Application 174

10.6.2 Limited Open Reduction 178

10.6.3 Open Reduction and Internal Fixation 178

10.6.3.1 Open Reduction and Internal Fixation of Shear Fractures (Volar Barton's, Radial Styloid) 178

10.6.3.2 Open Reduction and Internal Fixation of Joint Compression Fractures (Die-Punch Fractures) 180

10.6.3.3 Shear Plus Compression 180

10.6.3.4 Multifragmentary Combined Fractures 181

10.7 The Distal Radioulnar Joint 183

10.8 Postoperative Care 187

10.9 Complications 187

10.9.1 Pin Site Infection 187

10.9.2 Median Nerve Compression 187

10.9.3 Reflex Sympathetic Dystrophy 187

10.9.4 Malunion of the Distal Radius 187

10.9.5 Nonunion of the Distal Radius 187

10.9.6 Posttraumatic Osteoarthritis of the Radiocarpal Joint 188

10.10 Conclusions 188

References 188

Part III Fractures of the Spine, Pelvis, and Acetabulum

11 Fractures of the Spine

R. HU 193

11.1 Introduction 193

11.2 History 193

11.2.1 Internal Fixation and Fusion 193

11.2.2 Distraction Rod Fixation 194

11.2.3 Segmental Sublaminar Wires 194

11.2.4 Short-Segment Fixation 194

11.3 Initial Assessment and Management 195

11.3.1 Physical Examination 195

11.3.1.1 Neurological Examination 195

11.3.1.2 Sacral Reflexes 196

11.3.1.3 Corticosteroids 196

11.3.2 Initial Radiological Assessment 197

11.3.2.1 Plain Films and Tomography 197

11.3.2.2 Computed Tomography Scan 200

11.3.2.3 Myelography 200

11.3.2.4 Magnetic Resonance Imaging 201

11.4 Classification 203

11.5 Operative Decision-Making with Neurological and Biomechanical Goals 205

11.5.1 Indications 205

11.5.1.1 Does the Patient Have a Neurological Deficit? If so, to What Degree? 205

11.5.1.2 Are the Anterior Elements Intact? 206

11.5.1.3 Are the Posterior Elements Intact? 206

11.5.1.4 What Information to Assess with Imaging? 206

11.5.1.5 Will the Patient Tolerate Operative or Nonoperative Treatment? 206

11.6 Preparation for Surgery 207

11.6.1 Timing of Surgery 207

11.6.2 Patient Positioning 207

11.6.3 Intraoperative Blood Loss 208

11.7 Anatomy as Related to Surgical Approaches 208

11.7.1 Posterior Approach 208

11.7.1.1 Cervical Spine Posterior Approach 208

11.7.1.2 Cervical Spine Decompression 209

11.7.1.3 Thoracic Spine Posterior Approach 209

11.7.1.4	Lumbosacral Junction Posterior Approach	209	12.3.5	Type C – Unstable Fractures – Complete Disruption of the Posterior Arch (see Tables 12.1, 12.2)	254
11.7.2	Thoracolumbar and Lumbar Spine Decompression	209	12.3.6	Unusual Types of Fracture	255
11.7.3	Anterior Approach	211	12.3.6.1	Complex Fractures	255
11.7.3.1	Cervical Spine	211	12.3.6.2	Bilateral Sacroiliac Dislocation with an Intact Anterior Arch	255
11.7.3.2	Cervicothoracic Junction	212	12.3.6.3	Pelvic Disruptions Associated with Acetabular Fractures	255
11.7.3.3	Thoracic Spine	212	12.4	Natural History	255
11.7.3.4	Thoracolumbar Junction	212	12.5	Management of the Pelvic Disruption	257
11.7.3.5	Lumbar Spine	213	12.5.1	Assessment	257
11.7.3.6	Lumbosacral Junction	213	12.5.1.1	General Assessment	257
11.7.4	Decompression Anterior Approach	213	12.5.1.2	Specific Musculoskeletal Assessment	258
11.8	Fractures and Specific Management	214	12.5.1.3	Diagnosis of Pelvic Instability	260
11.8.1	Upper Cervical	214	12.5.2	Resuscitation	260
11.8.1.1	Atlas Injury	215	12.5.3	Provisional Stabilization	261
11.8.1.2	Atlas and Odontoid Injury	216	12.5.3.1	External Fixation or Pelvic Clamp	262
11.8.1.3	Odontoid Injury	216	12.5.3.2	Role of Skeletal Traction	263
11.8.1.4	C2 Injury	216	12.5.3.3	Early Internal Fixation	263
11.8.2	Lower Cervical Spine	216	12.5.4	Definitive Stabilization	265
11.8.3	Thoracic Spine	221	12.5.4.1	Stable Fractures (Type A)	265
11.8.4	Thoracolumbar Junction	223	12.5.4.2	Unstable Fractures (Type C)	266
11.8.4.1	Internal Fixation	224	12.5.4.3	Surgical Techniques	276
11.8.5	Lumbar Spine	228	12.5.4.4	Postoperative Care	287
11.8.6	Sacral Fractures	229	12.5.4.5	Complications	287
11.8.6	Osteoporotic Fractures	231	12.6	Conclusions	288
11.9	Postoperative Care	232		References	290
11.9.1	Brace Wear	232	13	Fractures of the Acetabulum	
11.9.2	Mobilization	233		M. TILE	291
11.9.3	Complications and Their Prevention	233	13.1	Introduction	291
11.9.4	Pedicle Screw Insertion	233	13.1.1	Natural History	291
11.9.5	Thromboembolic Disease	233	13.1.2	Surgical Anatomy	294
11.9.6	Urinary Care	234	13.1.3	Mechanism of Injury	295
11.10	Outcomes of Treatment of Spinal Injury	234	13.2	Assessment	296
11.11	Conclusions	234	13.2.1	Clinical Assessment	296
	References	235	13.2.2	Radiological Assessment	296
12	Fractures of the Pelvis		13.2.2.1	Special Radiographs of the Pelvis	296
	M. TILE	239	13.2.2.2	Specific Acetabular Views	296
12.1	Introduction	239	13.2.2.3	Tomography	298
12.2	Understanding the Injury	239	13.2.2.4	Computed Tomography	298
12.2.1	Ring Structure of the Pelvis	239	13.2.2.5	Magnetic Resonance Imaging	300
12.2.2	Anatomical Lesions	241	13.3	Classification	300
12.2.3	Stability of the Pelvis	241	13.4	Treatment	303
12.2.3.1	Sacroiliac Complex	243	13.4.1	Decision-Making	303
12.2.3.2	Pelvic Floor	244	13.4.2	Fracture Factors	303
12.2.4	Types of Injurious Forces Acting on the Pelvis	244	13.4.2.1	Nonoperative Management	303
12.2.5	Effect of Forces on Soft Tissue	246	13.4.3	Operative Management	308
12.3	Classification	246	13.4.3	Postoperative Care	334
12.3.1	Comprehensive Classification (from Tile 1988)	246	13.5	Complications	335
12.3.1.1	General Concepts	246	13.5.1	Nerve Injury	335
12.3.2	Type A Stable Fractures (Table 12.2)	247	13.5.2	Role of Total Hip Arthroplasty	335
12.3.3	Type B – Partially Stable Fractures (Table 12.2)	247	13.6	Conclusions	335
12.3.3.1	Open Book (Anteroposterior Compression) Fractures (B1, B3.1)	247		References	339
12.3.4	Partially Stable Fractures (Type B2)	250			
12.3.4.1	Lateral Compression Fractures (Tables 12.1, 12.2, 12.4)	250			

Part IV Fractures of the Lower Extremity

14 Subcapital and Intertrochanteric Fractures

J. SCHATZKER 343

- 14.1 **Anatomy and Blood Supply** 343
 - 14.1.1 Cross-Sectional Anatomy of the Head 343
 - 14.1.1.1 Neck Shaft Angle 343
 - 14.1.1.2 Greater Trochanter 343
 - 14.1.2 Blood Supply 344
- 14.2 **Classification** 344
- 14.3 **Subcapital Fractures** 345
 - 14.3.1 Classification 345
 - 14.3.2 History and Physical Examination 347
 - 14.3.3 Imaging Techniques 347
 - 14.3.3.1 X-Rays 347
 - 14.3.3.2 Bone Scan 348
 - 14.3.3.3 Computerized Axial Tomography 348
 - 14.3.3.4 Magnetic Resonance Imaging 348
 - 14.3.4 Surgical Treatment 348
 - 14.3.4.1 Method of Reduction 348
 - 14.3.4.2 Methods of Internal Fixation 350
 - 14.3.4.3 Methods of Joint Replacement 352
 - 14.3.5 Decision-Making 353
 - 14.3.5.1 Undisplaced Fractures 353
 - 14.3.5.2 Displaced Fractures 353
 - 14.3.5.3 Special Fracture Situations 355
 - 14.3.6 Postoperative Management 355
 - 14.3.7 Complications 355
 - 14.3.7.1 Nonunion 355
 - 14.3.7.2 Avascular Necrosis and Loss of Fixation 356
- 14.4 **Intertrochanteric Fractures** 357
 - 14.4.1 Surgical Anatomy and Classification 357
 - 14.4.2 History and Physical Examination 358
 - 14.4.3 Surgical Treatment 358
 - 14.4.3.1 Reduction 359
 - 14.4.3.2 Internal Fixation 359
 - 14.4.4 Postoperative Management 361
 - 14.4.5 Common Early and Late Postoperative Complications 362
- References** 365

15 Subtrochanteric Fractures of the Femur

J. SCHATZKER 367

- 15.1 **Biomechanical Considerations** 367
 - 15.1.1 Mechanical Forces 367
 - 15.1.2 Degree of Comminution 367
 - 15.1.3 Level of the Fracture 368
 - 15.1.4 Pattern of the Fracture 368
 - 15.1.5 Deformity 368
- 15.2 **Natural History** 368
- 15.3 **Indications for Open Reduction and Internal Fixation** 369
- 15.4 **Surgical Techniques** 370
 - 15.4.1 Diagnosis 370
 - 15.4.2 Classification 370
 - 15.4.3 Planning the Surgical Procedure 370
 - 15.4.3.1 Implants 370

- 15.4.3.2 Preoperative Planning 376
- 15.4.4 Surgery 379
 - 15.4.4.1 The Operating Table 379
 - 15.4.4.2 Positioning the Patient 379
 - 15.4.4.3 Surgical Approach for Plating 380
 - 15.4.4.4 Technique of Insertion of Guide Wires and Insertion of the Fixation Devices 381
 - 15.4.4.5 Bone Grafting 383
- 15.4.5 Postoperative Care 383
 - 15.4.5.1 Signs of Instability 383
 - 15.4.5.2 Infection 383
- References** 384

16 Fractures of the Femur

J. SCHATZKER 385

- 16.1 **Introduction** 385
- 16.2 **Factors Important in Evaluating the Mode of Treatment** 385
- 16.3 **Surgical Treatment** 386
 - 16.3.1 Timing of Surgery 386
 - 16.3.1.1 Multiple System Injuries 386
 - 16.3.1.2 Head Injury 387
 - 16.3.1.3 Open Fractures 388
 - 16.3.1.4 Vascular Injury 388
 - 16.3.1.5 Ipsilateral Neck Fracture or Dislocation of the Hip 388
 - 16.3.1.6 Ipsilateral Fracture of the Femoral Shaft and Ligamentous Disruption of the Knee 388
 - 16.3.1.7 Floating Knee Syndrome 389
 - 16.3.1.8 Isolated Fractures of the Femoral Shaft 389
 - 16.3.2 Surgical Technique 389
 - 16.3.2.1 Positioning the Patient, Skin Preparation, and Draping 389
 - 16.3.2.2 Surgical Approach 389
 - 16.3.2.3 Technique of Open Reduction 390
 - 16.3.2.4 Technique of Fracture Fixation 392
 - 16.3.2.5 Bone Grafting 405
 - 16.3.2.6 Wound Closure 405
 - 16.3.3 Postoperative Care 405
- 16.4 **Special Considerations: Open Fractures of the Femur** 405
- References** 406

17 Supracondylar Fractures of the Femur (33-A, B, and C)

J. SCHATZKER 409

- 17.1 **Introduction** 409
- 17.2 **Guides to Treatment and Indications for Surgery** 411
 - 17.2.1 Absolute Indications 412
 - 17.2.1.1 Intra-articular Fractures in Which Adequate Joint Congruity Cannot Be Restored by Manipulation 412
 - 17.2.1.2 Open Intra-articular Fractures 413
 - 17.2.1.3 Associated Neurovascular Injuries 413
 - 17.2.1.4 Ipsilateral Fracture of the Tibial Plateau or Patellar Fracture 414

17.2.1.5	Ipsilateral Fracture of the Tibia (the Floating Knee)	414
17.2.1.6	Multiple Injuries	414
17.2.1.7	Pathological Fractures	414
17.2.2	Relative Indications	414
17.3	Surgical Treatment	414
17.3.1	Timing of Surgery	414
17.3.2	History and Physical Examination	415
17.3.3	Radiological Examination	415
17.3.4	Classification	415
17.3.5	Planning the Surgical Procedure	416
17.3.6	Surgical Anatomy of the Distal Femur	417
17.3.7	Positioning and Draping the Patient	419
17.3.8	Surgical Exposure	419
17.3.8.1	Lateral Exposure	419
17.3.8.2	Anterior Exposure	420
17.3.9	Techniques of Reduction and Internal Fixation	421
17.3.9.1	Type A Fractures	421
17.3.9.2	Type B Fractures	426
17.3.9.3	Type C Fractures	427
17.3.9.4	Minimally Invasive Plate Osteosynthesis, the Condylar LCP and LISS	429
17.3.9.5	The Open Supracondylar Fracture	434
17.3.10	Bone Grafting	436
17.3.11	Methyl Methacrylate	436
17.4	Postoperative Care	437
17.5	Complications	437
17.6	Conclusions	438
	References	439

18 Fractures of the Patella

J. SCHATZKER 441

18.1	Introduction	441
18.2	Methods of Evaluation and Guides to Treatment	441
18.3	Classification	441
18.3.1	Osteochondral Fractures	441
18.3.2	Stellate Fractures	441
18.3.3	Transverse Fractures	442
18.3.4	Multifragmentary Displaced Fractures	442
18.4	Surgical Treatment	442
18.4.1	Undisplaced Fractures	442
18.4.2	Displaced Fractures	442
18.4.2.1	Surgical Approaches	443
18.4.2.2	Biomechanical Considerations	443
18.4.2.3	Techniques of Internal Fixation	443
18.5	Postoperative Care	444
	References	445

19 Fractures of the Tibial Plateau

J. SCHATZKER 447

19.1	Introduction	447
19.2	Classification and Guides to Treatment	448
19.2.1	Type I (41-B1)	448
19.2.2	Type II (41-B3.1)	449
19.2.3	Type III (41-B.2)	450

19.2.4	Type IV (41-B1, 41-B2, and 41-B3)	451
19.2.5	Type V (41-C1)	453
19.2.6	Type VI	454
19.2.7	Relationship of the Comprehensive Classification to the Six Fracture Types	455
19.2.8	Absolute Indications for Surgery	455
19.2.8.1	Open Fractures	455
19.2.8.2	Acute Compartment Syndrome	455
19.2.8.3	Associated Vascular or Neurological Injury	455
19.3	Methods of Assessment	456
19.3.1	History	456
19.3.2	Physical Examination	457
19.3.3	Radiological Examination	457
19.4	Surgical Treatment	458
19.4.1	Planning the Surgical Procedure	458
19.4.2	Approaches	458
19.4.3	Positioning the Patient	461
19.4.4	Timing the Surgical Procedure	461
19.4.5	Methods of Open Reduction and Internal Fixation	462
19.4.6	Internal Fixation of Different Fracture Types	465
19.4.6.1	Type I	465
19.4.6.2	Type II	465
19.4.6.3	Type III	465
19.4.6.4	Type IV	465
19.4.6.5	Type V	466
19.4.6.6	Type VI	466
19.4.7	Ligament and Meniscal Repair	467
19.4.8	Postoperative Care	467
19.5	Summary and Conclusions	468
	References	469

20 Fractures of the Tibia

M. TILE 471

20.1	Introduction	471
20.2	Natural History	471
20.2.1	Nonoperative School	472
20.2.2	Operative School	473
20.2.3	Plaster Disease	474
20.2.3.1	Compartment Syndromes	474
20.2.3.2	Reflex Sympathetic Dystrophy	475
20.2.3.3	Thromboembolic Disease	475
20.2.3.4	Severe Soft Tissue Injury	476
20.2.4	Factors Influencing the Natural History	476
20.2.4.1	Pathoanatomy of the Fracture	476
20.2.4.2	Soft Tissue Injury	478
20.2.4.3	Other Injuries to the Limb	478
20.2.4.4	Patient Factors	478
20.2.4.5	The Health Care Team	479
20.2.5	Summary	479
20.3	Assessment	479
20.3.1	Clinical Assessment	479
20.3.1.1	History	479
20.3.1.2	Physical Assessment	479
20.3.2	Radiological Assessment	481
20.4	Management	482
20.4.1	Decision-Making	482
20.4.2	Nonoperative Treatment	482
20.4.3	Indications for Surgery	483
20.4.3.1	Primary Indications	484

20.4.3.2	Delayed Primary Indications	492
20.4.3.3	Secondary Indications	492
20.4.4	Role of Amputation in Severe Tibial Fractures	492
20.4.5	Timing of Surgery	492
20.4.6	Surgical Methods	494
20.4.6.1	Approaches	494
20.4.6.2	Reduction Techniques	496
20.4.6.3	Fixation	496
20.4.6.4	Wound Closure	517
20.4.6.5	Postoperative Course	518
20.5	Conclusions	518
	References	520

21 Fractures of the Distal Tibial Metaphysis Involving the Ankle Joint: The Pilon Fracture

D. STEPHEN 523

21.1	Introduction	523
21.2	Overview	523
21.2.1	Nature of the Injury	523
21.2.1.1	Axial Compression	523
21.2.1.2	Shear (Tension)	524
21.2.1.3	Combined	525
21.2.2	State of the Bone	526
21.2.3	State of the Soft Tissues	526
21.2.4	Technical Difficulties	527
21.2.5	The Dilemma	526
21.2.6	Summary	528
21.3	Classification	529
21.3.1	Comprehensive Classification	529
21.3.2	Use of Classification in Decision-Making	529
21.3.2.1	Fibula	529
21.3.2.2	Articular Surface of the Tibia	529
21.3.2.3	Distal Tibial Metaphysis	529
21.3.3	Personality of the Fracture	531
21.4	Assessment	534
21.4.1	Clinical	534
21.4.2	Radiological	534
21.5	Indications for Surgery	534
21.5.1	Minimal Displacement	534
21.5.2	Significant Displacement	535
21.5.2.1	Operable	536
21.6	Surgical Technique	537
21.6.1	Timing	537
21.6.2	Approach	539
21.6.2.1	Soft Tissue	539
21.6.2.2	Skeletal Tissue	539
21.6.3	Technique of Internal Fixation	540
21.6.3.1	Without Fibular Fracture	540
21.6.3.2	With Fibular Fracture	540
21.6.4	Wound Closure	545
21.6.5	Postoperative Care	546
21.6.5.1	Early	546
21.6.5.2	Late	547
21.7	Common Pitfalls of Treatment	547
21.7.1	Poor Decision-Making	547
21.7.2	Operating Through Poor Skin	547
21.7.3	Technical Difficulties with the Fibula	547

21.7.4	Technical Difficulties with the Tibial Fracture	547
21.7.5	Poor Postoperative Care	547
21.8	Late Reconstruction: Malunion	548
	References	550

22 Fractures of the Ankle

M. TILE 551

22.1	Introduction	551
22.1.1	Basic Principles	551
22.1.2	Anatomical Considerations	551
22.1.2.1	Stability	551
22.1.2.2	Congruity	551
22.1.2.3	Physiology	552
22.1.2.4	Pathoanatomy	552
22.1.3	Natural History	554
22.1.4	Mechanism of Injury	557
22.1.4.1	Supination–Adduction	557
22.1.4.2	Eversion–Abduction	558
22.2	Classification	559
22.2.1	Introduction	559
22.2.2	Comprehensive Classification (Fig. 22.14)	561
22.2.2.1	Type A	562
22.2.2.2	Type B	562
22.2.2.3	Type C	563
22.2.2.4	Isolated Medial Malleolus Fracture	564
22.3	Assessment of Stability	564
22.3.1	Clinical Assessment	564
22.3.1.1	History	564
22.3.1.2	Physical Examination	565
22.3.2	Radiological Assessment	565
22.3.2.1	Lateral Complex: Fibula and Tibiofibular Syndesmosis	566
22.3.2.2	Talus	568
22.3.2.3	Posterior Tibial Process	568
22.3.2.4	Medial Complex	568
22.4	Management	569
22.4.1	Decision-Making	569
22.4.1.1	Type A	569
22.4.1.2	Types B and C	570
22.4.1.3	Isolated Medial Malleolar Fracture	571
22.4.2	Surgical Technique	571
22.4.2.1	Tourniquet	571
22.4.2.2	Timing	573
22.4.2.3	Incisions	573
22.4.2.4	Open Reduction and Internal Fixation	574
22.4.3	Wound Closure	584
22.4.4	Postoperative Program	584
22.4.4.1	Immediate Management	584
22.4.4.2	Early Motion	584
22.5	Special Problems in Ankle Fractures	584
22.5.1	Open Ankle Fractures	584
22.5.2	Ankle Fractures in the Elderly	585
22.5.3	Primary Ankle Arthrodesis	586
22.5.4	Fibular Lengthening for Malunion	586
22.5.5	Supramalleolar Osteotomy	587
22.5.6	Ankle Fractures in Adolescents	587
	References	589

23 Fractures of the Talus

M. TILE 591

23.1 Introduction 591**23.2 Anatomical Considerations 591****23.2.1 Vascular Anatomy 591****23.2.1.1 Extraosseous Arterial Supply 592****23.2.1.2 Intraosseous 593****23.2.1.3 Summary 593****23.2.2 Mechanism of Injury 595****23.2.2.1 Common Pattern 595****23.2.2.2 Atypical Patterns 596****23.2.2.3 Total Dislocation of the Talus 596****23.3 Classification and Natural History 597****23.3.1 Fractures of the Body of the Talus 597****23.3.2 Fractures of the Talar Neck 597****23.3.2.1 Type A: Undisplaced Fractures of the Talar Neck 597****23.3.2.2 Type B: Displaced Fractures of the Talar Neck with Subluxation of Subtalar Joint 597****23.3.2.3 Type C: Displaced Fractures of the Talar Neck with Posterior Dislocation of the Body 599****23.3.3 Subtalar Dislocation 599****23.3.4 Total Dislocation of the Talus 601****23.4 Management 604****23.4.1 Assessment 604****23.4.1.1 Clinical Assessment 604****23.4.1.2 Radiological Assessment 604****23.4.2 Decision-Making 605****23.4.2.1 Fractures of the Body 605****23.4.2.2 Fractures of the Talar Neck 606****23.4.3 Surgical Technique 608****23.4.3.1 Timing 608****23.4.3.2 Antibiotics 608****23.4.3.3 Tourniquet 609****23.4.3.4 Skin Approaches 609****23.4.3.5 Stable Internal Fixation 611****23.4.3.6 Postoperative Care 611****23.4.4 Special Problems 616****23.4.4.1 Open Fractures and Fracture-Dislocations 616****23.4.4.2 Comminuted Fractures of the Talar Body 617****References 617****24 Fractures of the Calcaneus**

M. TILE 619

24.1 Introduction 619**24.2 Anatomy 620****24.3 Pathoanatomy****(Mechanism of Injury; Fig. 24.3) 621****24.4 Classification 621****24.5 Assessment 623****24.5.1 Clinical Assessment 623****24.5.2 Radiographic Assessment 624****24.6 Decision-Making 626****24.6.1 Fracture Factors 626****24.6.2 Patient Factors 626****24.7 Treatment 626****24.7.1 Nonoperative Treatment 626****24.7.2 Operative Treatment 627****24.7.2.1 General Aspects 627****24.7.2.2 Specific Aspects 627****24.8 Postoperative Care 631****24.9 Prognosis and Results 632****24.10 Conclusions 633****References 633****25 Injuries of the Midfoot and Forefoot**

D. J. G. STEPHEN 635

25.1 Fractures of the Navicular 635**25.1.1 Anatomy 635****25.1.2 Treatment 635****25.2 Fractures of the Cuboid 638****25.3 Fractures of the Metatarsals 638****25.3.1 Anatomy 638****25.3.2 Treatment 638****25.3.3 Fractures of the Proximal Fifth Metatarsal 640****25.3.3.1 Anatomy 640****25.3.3.2 Clinical and Radiological Diagnosis 643****25.3.3.3 Treatment 644****25.4 Fractures of the Phalanges 645****25.5 Tarsometatarsal (Lisfranc) Fracture-Dislocations 646****25.5.1 Anatomy 646****25.5.2 Mechanism and Classification 647****25.5.3 Clinical and Radiological Diagnosis 647****25.5.4 Treatment 648****25.6 Dislocations of the Metatarsophalangeal Joints 651****25.7 Compartment Syndromes of the Foot 653****References 654****Subject Index 657**