

Comprehensive Atlas of Upper and Lower Extremity Reconstruction



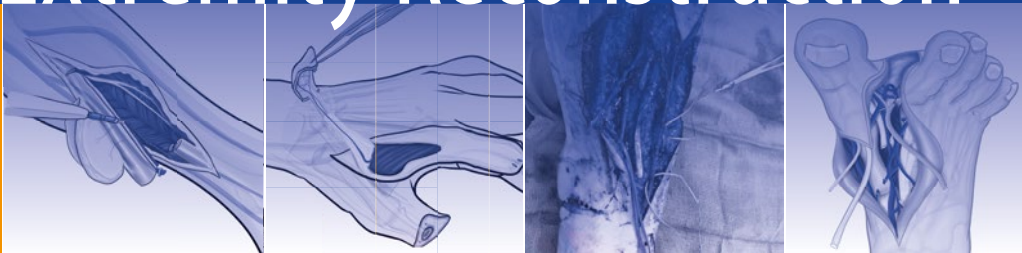

From Primary Closure
to Free Tissue Transfer

Efstathios Karamanos
Bao-Quynh Julian
Douglas T. Cromack



Springer

Efstathios Karamanos

Bao-Quynh Julian • Douglas T. Cromack

Comprehensive Atlas of Upper and Lower Extremity Reconstruction

From Primary Closure to Free Tissue
Transfer



Springer

Efstathios Karamanos
Department of Surgery,
Division of Plastic Surgery
UT Health San Antonio
San Antonio, TX, USA

Bao-Quynh Julian
Department of Surgery,
Division of Plastic Surgery
UT Health San Antonio
San Antonio, TX, USA

Douglas T. Cromack
Department of Orthopaedic Surgery
UT Health San Antonio
San Antonio, TX, USA

ISBN 978-3-030-74231-7 ISBN 978-3-030-74232-4 (eBook)
<https://doi.org/10.1007/978-3-030-74232-4>

© The Editor(s) (if applicable) and The Author(s), under exclusive license to Springer Nature Switzerland AG 2021

This work is subject to copyright. All rights are solely and exclusively licensed by the Publisher, whether the whole or part of the material is concerned, specifically the rights of translation, reprinting, reuse of illustrations, recitation, broadcasting, reproduction on microfilms or in any other physical way, and transmission or information storage and retrieval, electronic adaptation, computer software, or by similar or dissimilar methodology now known or hereafter developed.

The use of general descriptive names, registered names, trademarks, service marks, etc. in this publication does not imply, even in the absence of a specific statement, that such names are exempt from the relevant protective laws and regulations and therefore free for general use.

The publisher, the authors, and the editors are safe to assume that the advice and information in this book are believed to be true and accurate at the date of publication. Neither the publisher nor the authors or the editors give a warranty, expressed or implied, with respect to the material contained herein or for any errors or omissions that may have been made. The publisher remains neutral with regard to jurisdictional claims in published maps and institutional affiliations.

This Springer imprint is published by the registered company Springer Nature Switzerland AG
The registered company address is: Gewerbestrasse 11, 6330 Cham, Switzerland

Contents

1	Evolution of Extremity Reconstruction	1
	Introduction	1
	Background	1
	Osseous Healing and Fixation	1
	Neurovascular Reconstruction	2
	Soft Tissue Coverage	2
	Summary	3
	Suggested Reading	3
2	Insetting an Extremity Flap: Hints for a Successful Outcome	5
	Introduction	5
	Technical Concepts and Tips	8
	Preoperative Planning and Flap Design	8
	Flap Selection and Angiogenesis	9
	Flap Insetting and Soft Tissue Closure	9
	Ergonomics and Teamwork	11
	Suggested Reading	14
3	Postoperative Monitoring and Recovery	17
	Introduction	17
	Basic Concepts	17
	Dangling Protocol	22
	Suggested Reading	23
4	Primary Closure: Simple, Intermediate, and Complex	
	Closure of Wounds	25
	Introduction	25
	Suture and Needle Selection	25
	Types of Closure	26
	References	28
5	Skin Grafting	29
	Introduction	29
	Technique	30
	Donor Site	34
	Suggested Reading	35

6	Pedicle Characteristics	37
	Introduction	37
	Suggested Reading	38
7	Recipient Vessels Dissection for Vascular Access	39
	Introduction	39
	Lower Extremity	39
	Common Femoral Artery	39
	Above the Knee Popliteal Artery	40
	Below the Knee Popliteal Artery	41
	Posterior Tibial Artery	42
	Anterior Tibial Artery	44
	Peroneal Artery	45
	Upper Extremity	48
	Radial Artery	48
	Ulnar Artery	48
	Brachial Artery	48
	Suggested Reading	49
8	Local Soft Tissue Rearrangement: The Random V–Y Flap, Rhomboid Flap, Random Rotational Flap, and Z-Plasty	51
	Introduction	51
	Rhomboid Flap	51
	Rotational Flap	51
	V–Y Advancement Flap	52
	Z-Plasty Flap	53
	Keystone Flap	57
9	Reconstructing the Fingertip: The Moberg, Atasoy, and Kutler Flaps	61
	Introduction	61
	The Moberg Flap	62
	The Atasoy Flap	64
	The Kutler Flap	65
	Hints and Tips	66
	When to Use the Flap	66
	What to Be Aware of	66
	Suggested Reading	67
10	The First Dorsal Metacarpal Artery Flap	69
	Introduction	69
	Case Presentation	69
	Anatomy	70
	Markings	72
	Flap Dissection	74
	Hints and Tips	78
	When to Use the Flap	78
	What to Be Aware of	78
	Suggested Reading	78

11	Heterodigital Flaps: The Littler Flap	79
	Introduction	79
	Anatomy	79
	Markings	80
	Surgical Technique	82
	Hints and Tips	83
	When to Use the Flap	83
	What to Be Aware of	83
	Suggested Reading	83
12	The Posterior Interosseous Artery Fasciocutaneous Flap	85
	Introduction	85
	Case Presentation	86
	Anatomy	86
	Markings	88
	Flap Dissection	89
	Hints and Tips	93
	When to Use the Flap	93
	What to Be Aware of	93
	Suggested Reading	93
13	The Radial Forearm Flap	95
	Introduction	95
	The Radial Forearm Fasciocutaneous Flap	95
	Case Presentation	95
	Anatomy	97
	Markings	100
	Flap Dissection	101
	Hints and Tips	105
	When to Use the Flap	105
	What to Be Aware of	106
	Suggested Reading	106
14	The Ulnar Forearm Fasciocutaneous Flap	107
	Introduction	107
	Case Presentation	108
	Anatomy	109
	Markings	110
	Flap Dissection	111
	Hints and Tips	113
	When to Use the Flap	113
	What to Be Aware of	113
	Suggested Reading	114
15	The Lateral Arm Flap	115
	Introduction	115
	Case Presentation	115

Anatomy	117
Markings	121
Flap Dissection	123
Hints and Tips	128
When to Use the Flap	128
What to Be Aware of	128
Suggested Reading	128
16 The Pectoralis Major Flap	129
Introduction	129
Case Presentation	130
Anatomy	131
Markings	133
Flap Dissection	134
Hints and Tips	139
When to Use the Flap	139
What to Be Aware of	139
Suggested Reading	139
17 Latissimus Dorsi Flap	141
Introduction	141
Case Presentation	142
Anatomy	143
Markings	145
Flap Dissection	146
Hints and Tips	151
When to Use the Flap	151
What to Be Aware of	152
Suggested Reading	152
18 The Scapular/Parascapular Flap: The Chimeric Flap Based on the Subscapular Arterial System	153
Introduction	153
Case Presentation	153
Anatomy	155
Markings	157
Flap Dissection	160
The Scapular/Parascapular Flap Dissection	160
The Chimeric Osseocutaneous Flap Dissection	162
Hints and Tips	165
When to Use the Flap	165
What to Be Aware of	165
Suggested Reading	166
19 The Superficial Circumflex Iliac Artery Perforator Flap	167
Introduction	167
Case Presentation	167

Anatomy	169
Markings	170
Flap Dissection	172
Hints and Tips	175
When to Use the Flap	175
What to Be Aware of	175
Suggested Reading	176
20 The Rectus Abdominus Muscle Flap	177
Introduction	177
Case Presentation	178
Anatomy	179
Markings	181
Flap Dissection	182
Hints and Tips	189
When to Use the Flap	189
What to Be Aware of	189
Suggested Reading	189
21 The Anterolateral Thigh Flap	191
Introduction	191
Case Presentation	192
Anatomy	193
Markings	197
Flap Dissection	198
Hints and Tips	202
When to Use the Flap	202
What to Be Aware of	202
Suggested Reading	207
22 The Tensor Fascia Lata Muscle Flap	209
Introduction	209
Case Presentation	210
Anatomy	211
Markings	212
Flap Dissection	215
Hints and Tips	218
When to Use the Flap	218
What to Be Aware of	219
Suggested Reading	219
23 The Anteromedial Thigh Flap	221
Introduction	221
Case Presentation	221
Anatomy	222
Markings	224
Flap Dissection	224

Hints and Tips	226
When to Use the Flap	226
What to Be Aware of	227
Suggested Reading	227
24 The Rectus Femoris Muscle Flap	229
Introduction	229
Case Presentation	230
Anatomy	231
Markings	232
Flap Dissection	234
Hints and Tips	236
When to Use the Flap	236
What to Be Aware of	236
Suggested Reading	237
25 The Sartorius Muscle Flap	239
Introduction	239
Case Presentation	239
Anatomy	240
Markings	241
Flap Dissection	242
Hints and Tips	245
When to Use the Flap	245
What to Be Aware of	245
Suggested Reading	245
26 The Gracilis Muscle Flap	247
Introduction	247
Case Presentation	247
Anatomy	249
Markings	250
Flap Dissection	251
Hints and Tips	256
When to Use the Flap	256
What to Be Aware of	256
Suggested Reading	257
27 The Gastrocnemius Flap	259
Introduction	259
Case Presentation	259
Anatomy	260
Markings	261
Flap Dissection	262
Hints and Tips	267
When to Use the Flap	267
What to Be Aware of	267
Suggested Reading	268

28	The Soleus Flap	269
	Introduction	269
	Case Presentation	269
	Anatomy	271
	Markings	275
	Flap Dissection	276
	Hints and Tips	281
	When to Use the Flap	281
	What to Be Aware of	281
	Suggested Reading	281
29	The Medial Sural Artery Perforator Flap	283
	Introduction	283
	Case Presentation	283
	Anatomy	284
	Markings	286
	Flap Dissection	288
	Hints and Tips	291
	When to Use the Flap	291
	What to Be Aware of	291
	Suggested Reading	292
30	The Free Fibula Osseous/Osseocutaneous Flap	293
	Introduction	293
	Case Presentation	294
	Anatomy	295
	Markings	298
	Flap Dissection	299
	Hints and Tips	311
	When to Use the Flap	311
	What to Be Aware of	312
	Suggested Reading	312
31	The Reversed Superficial Sural Artery Flap	313
	Introduction	313
	Case Presentation	313
	Anatomy	314
	Markings	316
	Flap Dissection	317
	Hints and Tips	321
	When to Use the Flap	321
	What to Be Aware of	321
	Suggested Readings	321
32	The Dorsalis Pedis Fasciocutaneous Flap	323
	Introduction	323
	Case Presentation	323

Anatomy	325
Markings	328
Flap Dissection	330
Hints and Tips	333
When to Use the Flap	333
What to Be Aware of	333
Suggested Reading	333
33 Toe-to-Thumb Transfer	335
Introduction	335
Case Presentation	336
Anatomy	337
Dorsal Anatomy	337
Plantar Anatomy	341
Markings	348
Flap Dissection	351
Donor Site Preparation	355
Sequence of Toe-to-Thumb Attachment	355
Hints and Tips	360
When to Use the Flap	360
What to Be Aware of	360
Suggested Reading	361
34 The Propeller Perforator Flap	363
Introduction	363
Principles	364
Flap Design	364
Perforator Selection	365
Dissection of the Perforator	366
Rotation of the Flap	366
Suggested Reading	369
Index	371