Stephen L Kates | Olivier Borens

Principles of Orthopedic Infection Management



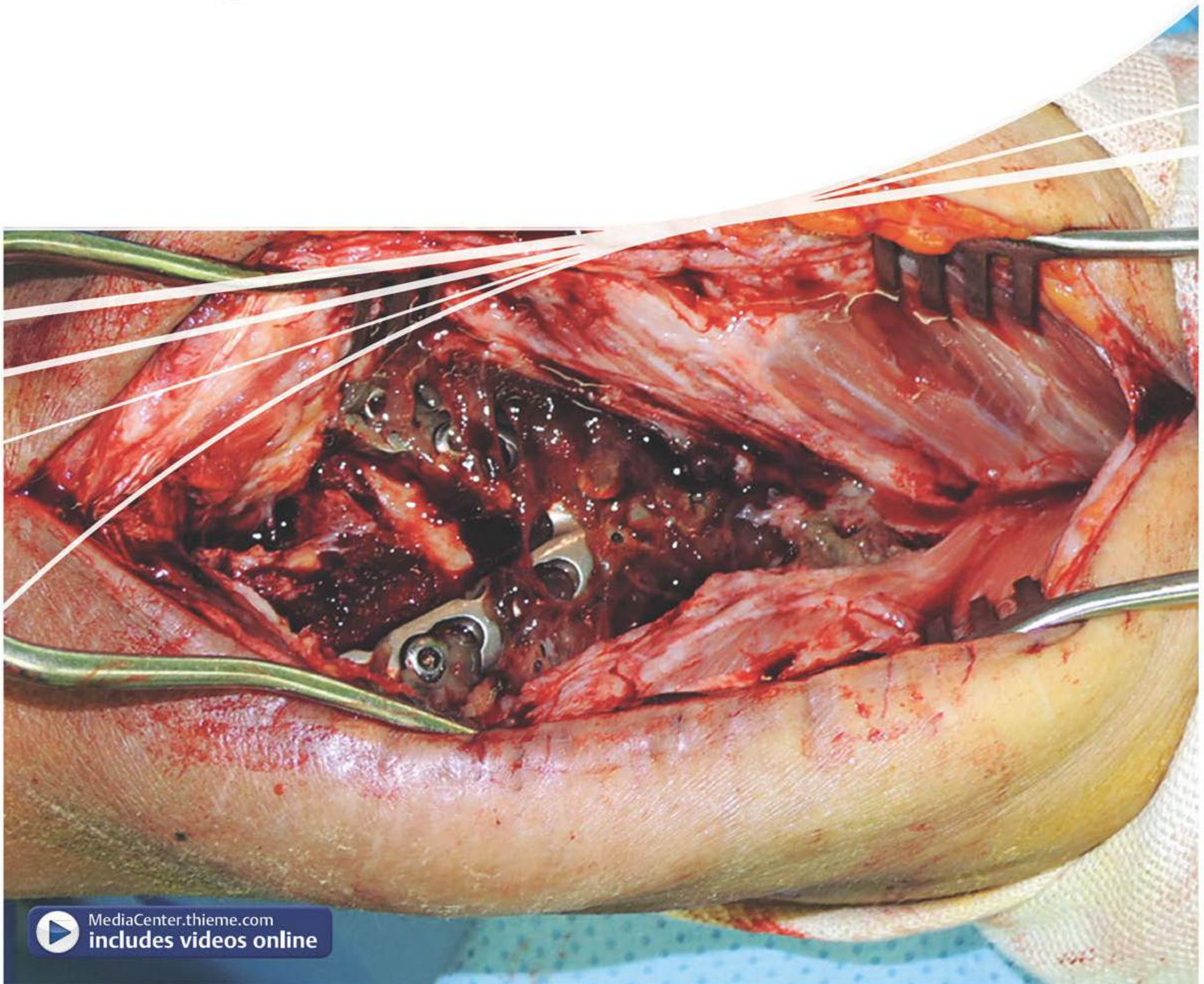

Front matter

Fore word	V
Pre face	VI
Acknowledgments	VII
Contributors	VIII

Section 1
Principles

1	Implant-associated biofilm	
	Kohei Nishitani, Karen de Mesy Bentley, John L Daiss	3
2	Host immunity	
	John L Daiss, Edward M Schwarz	19
3	Microbiology	
	Virginia Post, R Geoff Richards, T Fintan Moriarty	29
4	Prevention of intraoperative infection	
	Erlangga Yusuf, Olivier Borens	45
5	Systemic antibiotics	
	Werner Zimmerli, Parham Sendi	63
6	Local delivery of antibiotics and antiseptics	
	Völker Alt	77
7	Diagnostics	
	Stéphane Corvec, María Eugenia Portillo, Josephina A Vossen, Andrej Trampuz, Peter J Haar	91

Section 2
Special situations

8	Open fractures	
	Charalampos G Zalavras	123
9.1	Infection after fracture	
	Martin A McNally	139
9.2	Infected nonunion	
	Johan Lammens, Peter E Ochsner, Martin A McNally	167
10	Infection after joint arthroplasty	
	Antonia F Chen, Carlo L Romanò, Lorenzo Drago, Javad Parvizi	189
11.1	Septic arthritis	
	Anna Conen, Olivier Borens	213
11.2	Septic arthritis after anterior cruciate ligament surgery	
	Parag Sancheti, AJ Electricwala, Ashok Shyam, Kailash Patil	227
12	Spondylodiscitis	
	Paul W Millhouse, Caleb Behrend, Alexander R Vaccaro	235
13	Soft-tissue infections	
	Sven Hungerer, Mario Morgenstern	245
14	Open wounds	
	Jorge Daniel Barla, Luciano Rossi, Yoav Rosenthal, Steven Velkes	265

Section 3

Cases

15.1	Acutely infected tibial nail James F Kellam	283
15.2	Acutely infected lateral malleolar fracture A Samuel Flemister Jr	289
15.3	Acutely infected proximal humerus after soft-tissue repair Matthias A Zumstein	293
15.4	Infected tibial delayed union with broken implants Christoph Sommer	297
15.5	Acutely infected proximal femoral fracture— dynamic hip screw Stephen L Kates	309
15.6	Acutely infected proximal femoral fracture— proximal femoral nail Michael J Zegg, Christian Kammerlander	313
16.1	Chronically infected distal tibial fracture Zhao Xie	319
16.2	Chronically infected proximal tibial fracture Zhao Xie	325
16.3	Chronically infected distal femoral fracture Chang-Wug Oh	331
16.4	Chronically infected hip hemiarthroplasty Tak-Wing Lau	337
16.5	Chronically infected distal radial fracture Peter JLJebson, David C Ring, George SM Dyer	345
17	Acute osteomyelitis of the femur Peter E Ochsner	351
18	Chronic osteomyelitis of the tibia Peter E Ochsner	357
19.1	Implant removal—infected nonunion of the distal humerus Jong-Keon Oh	361
19.2	Implant removal—infected nonunion of the tibia Jong-Keon Oh	369
19.3	Implant removal—chronically infected total hip arthroplasty Olivier Borens	379
19.4	Implant removal—chronic infection after total knee arthroplasty Craig J Della Valle	383
19.5	Implant removal—infected total knee replacement Stephen L Kates, Christopher J Drinkwater	391
19.6	Implant removal—infected total shoulder arthroplasty Arthur Grzesiak, Alain Farron	401
19.7	Implant removal—acutely infected total ankle arthroplasty Lisca Drittenbass, Xavier Crevoisier, Mathieu Assal	409
19.8	Implant removal—chronically infected total elbow arthroplasty Anjan P Kaushik, John C Elfar	415
20	Pediatric osteomyelitis Theddy Slongo	423
20.1	Osteomyelitis of the distal tibia Theddy Slongo	429
20.2	Osteomyelitis of the proximal humerus Theddy Slongo	435
20.3	Postoperative osteomyelitis of the tibia Theddy Slongo	443
20.4	Osteomyelitis/septic arthritis of the proximal femur in a toddler Theddy Slongo	453
21	Treatment of infection with limited resources Zhao Xie	463
Glossary		469
Index		473